Tumor inchado de Pott e empiema epidural em paciente pediátrico

Caso Clínico

Autores

Vicky Galstyan-Minasova

La Fe University and Polytechnic Hospital. Valencia, Spain. University of Valencia

Agustín Alamar-Velazquez

La Fe University and Polytechnic Hospital. Valencia, Spain.

Isabel Ibáñez-Alcañiz La Fe University and Polytechnic Hospital. Valencia, Spain

María José Lesmas-Navarro La Fe University and Polytechnic Hospital. Valencia, Spain

Miguel Armengot-Carceller

La Fe University and Polytechnic Hospital. Valencia, Spain. University of Valencia

Resumo

We report a case of a 12-year-old adolescent diagnosed with Pott's puffy tumor (PPT) and epidural empyema as a complication of acute rhinosinusitis.

PPT is described as an inflammation in the frontal region due to the formation of a subperiotic abscess and osteomyelitis of the frontal bone. Although uncommon nowadays, this entity usually appears in adolescents, and it is frequently associated with intracranial complications.

Early diagnosis, antibiotic therapy and endoscopic treatment when required are essential to avoid the risk of intracranial progression.

Keywords: Pott's puffy tumor, epidural empyema, frontal sinusitis.

Introduction

Pott's puffy tumor (PPT) refers to the frontal subperiosteal abscess, that manifests as swelling in the frontal region associated with osteomyelitis¹. First described by Percival Pott in 1760 as a lesion led by trauma, was later related to a complication from frontal sinusitis².

Adolescents are the most affected group, although it can also happen to adults. The infection spread through bone erosions or septic thrombosis (through Haversian canal), which explains why it is often associated with orbital and intracranial complications such as meningitis, epidural empyema, and venous sinus thrombosis³.

Even though it is a very rare entity since the beginning of the use of antibiotics, it can still occur when the sinusitis is misdiagnosed or not properly treated. Early diagnosis and effective antibiotic and endoscopic treatment when required, are essential to prevent intracranial progression and reduce morbidity and mortality⁴.

Correspondência: Vicky Galstyan-Minasova vic.galstian@gmail.com

Artigo recebido a 22 de Novembro de 2023. Aceite para publicação a 7 de Março de 2024.

Case description

We present a case of a 12-year-old patient who manifested symptoms of fever, purulent rhinorrhea, and incipient frontal swelling. Oral antibiotics (amoxicillin - 500mg/ 8h) and corticosteroids (prednisone - 0,5 mg/kg/24h) were prescribed by the pediatrician but 48 hours after initiating treatment symptoms worsened with appearance of headache, a temperature of up to 39 degrees, and increase of the frontal swelling (Fig.1) the patient was referred to our center.

CT-scan presented occupation of the frontal sinuses and the anterior ethmoidal cells, right preseptal cellulitis and a frontal subperiosteal abscess (8x34x29mm) spreading intracranially through a frontal epidural empyema (8x38x23mm) (Fig.2).

A limited endoscopic sinus surgery was performed to remove ostiomeatal complex pathology with drainage of the right maxillary through an antrostomy, opening of the anterior ethmoidal cells and a Draf I procedure on the right frontal sinus, as it was the largest and most affected sinus in the CT scan. Frontal subperiosteal abscess was successfully drained through a supraorbital incision and a drain was left for 48 hours. The drainage of the frontal abscess presented abundant pus discharge, unlike the sinus drainage, where the material had mucous characteristics. Microbiology reported a Eikenella corrodens in the purulent discharge. The patient was treated initially with an intravenous antibiotic combination of cefotaxime (200 mg/kg/24h) and metronidazole (30 mg/kg/24h). After the culture result and sensitivity tests, metronidazole was withdrawn since isolated treatment with a third-generation cephalosporin such as cefotaxime guarantees coverage of gramm-negative microorganisms. The patient completed a 3-week intravenous treatment with cefotaxime only, continuing after discharge with oral Levofloxacin for 3 more weeks. The patient was also evaluated by neurosurgery, who decided on conservative management of the frontal epidural empyema with close monitoring. The patient did not present any other neurological symptoms besides the frontal headache. The control MRI performed 2 weeks after drainage confirmed radiological improvement of the sinusopathy and absence of intracranial collections, showing only residual meningeal uptake in the previous empyema region. The patient recovered without sequelae.

Figure 1

Pott's puffy tumor. Swelling in the frontal region due to a frontal subperiosteal abscess

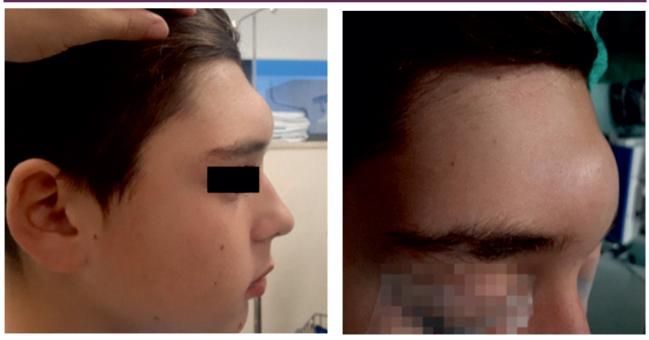

Figure 2

Computed tomography (CT). Axial (A) and sagittal (B) post contrast computed tomography demonstrating a frontal subperiosteal abscess (*) and a frontal epidural empyema (arrow).

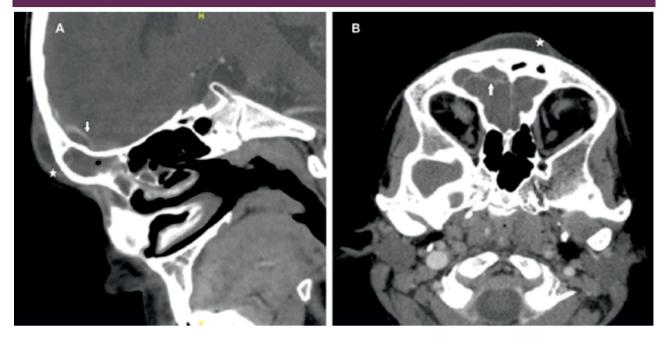

Discussion

Although very rare, this complication might occur after an episode of partially treated acute sinusitis or a delayed diagnosis. It has also been associated with frontal trauma, presenting in a more subacute form. In the differential diagnosis we must include skin and soft tissue infections, frontal hematomas and both benign and malignant soft tissue, bone, and frontal sinus tumors⁵.

The anatomy of the frontal sinuses and their vascular structure could be the reason for PPT and it's frequent association with orbital and intracranial complications. The thin-walled and valveless vessels called diploic veins drain the frontal sinuses and they might be responsible of facilitating hematogenous spread of sinus infection⁶.

Some intracranial complications associated with this entity are meningitis, subdural and epidural empyema, cerebral abscess, and cavernous or superior sagittal sinus thrombosis, which can lead to serious damage if treatment is not started immediately. These complications may be asymptomatic until late in their course specially when the frontal lobe is involved. Special attention should be given to symptoms such as headache, nausea, vomiting, nuchal rigidity, or seizures that suggest intracranial complications^{7,8}.

An imaging evaluation will be required to document presence of infectious conditions and the extent of them. Both CT and MRI are valid imaging technologies for the diagnosis of this condition. Although MRI provides superior soft tissue resolution and it is preferred for the diagnosis of intracranial complications, the imaging test of choice is contrast-enhanced cranial CT-scan, due to its superior depiction of air-bone and air-soft tissue interfaces. that allows a better assessment of the sinus anatomy and pathology what is essential for the surgeon^{9,10}. The most effective way to manage PPT involves using a combination of targeted antibiotics and surgical drainage when required, depending on the extent of the infection and intracranial implication. Acting quickly and effectively is crucial to prevent intracranial complications, like the epidural abscess described in our case report. Starting antibiotic treatment promptly when PPT is suspected and adjusting it based on lab results to target the specific bacteria causing the infection is essential. Typically,

we start with a broad-spectrum antibiotic like third generation cephalosporin, which can penetrate the blood-brain barrier effectively. The supraciliary incision allows easy and safe access to drain the PPT without big cosmetic concerns related to the scar¹¹. Performing endoscopic sinus surgery in cases of PPT will not always be necessary and should be determined on a case-by-case basis. Factors such as the severity of the condition, presence of intracranial complications, response to conservative treatments, and individual patient considerations should be considered when deciding on the appropriate treatment. In some cases, surgical intervention may be warranted to address underlying sinus pathology contributing to the condition or to drain abscesses effectively, however, there are also reports in which the response has been favorable with isolated antibiotic treatment¹².

Traditionally, the surgical management of PPT typically required an external approach. This method allowed for clear visualization of frontal sinus lesions but posed the risk of undesirable facial scarring. Recent advancements in technology and surgical techniques have expanded the use of endoscopic approaches, even extending to skull base and orbital pathology. With growing expertise and refined techniques, the success rates of endoscopic intranasal frontal sinusotomy now exceed those of external approaches¹³. The long-term outcomes of endonasal treatment in patients with Pott's puffy tumor demonstrate promising results. Studies have shown sustained resolution of symptoms and favorable disease control in most cases following endonasal surgical intervention. Specifically, the endoscopic approach offers several advantages, including improved visualization of affected areas, thorough removal of infected tissue, and effective drainage of sinus contents, which contribute to reduced rates of recurrence. Additionally, the endonasal approach minimizes the risk of cosmetic disfigurement and facial scarring associated with external surgical techniques. The decision between Draf I and Draf III in the treatment of Pott's puffy tumor should be individualized based on the specific characteristics of the patient's disease and their overall health status. While Draf I offers a less invasive option with quicker recovery, Draf III provides more extensive disease clearance and may be necessary for cases with significant disease involvement. Careful consideration of the risks and benefits of each approach is essential to optimize patient outcomes.

Longitudinal follow-up studies have reported high patient satisfaction rates and low incidence of complications, highlighting the efficacy and safety of endonasal surgery in the management of PPT. Moreover, advancements in surgical technology and techniques continue to enhance the outcomes of endonasal procedures, further solidifying its role as a preferred treatment modality for this condition. However, in case of failure or difficulty accessing the frontal sinus endoscopically, external access must still be considered as an alternative in the treatment of PPT ¹³. In our case, given that the patient had presented an unfavorable evolution despite conservative treatment, with an increase in the size of the frontal abscess and intracranial extension, a surgical approach was decided combining both endonasal and external approaches, associated with intravenous antibiotic treatment. Antibiotic treatment should be prolonged for at least 6 weeks and a common combination is a thirdgeneration cephalosporin, metronidazole, and vancomycin, that could be modified based on culture results. Cultures from patients with PPT very often reveal polymicrobial involvement and a significant number of anaerobic when intracranial complications are encountered. In our case Eikenella corrodens was isolated. that is a Gram-negative facultative anaerobic bacillus, commensal of the human mouth and upper respiratory tract, capable of acting as an opportunistic pathogen and causing abscesses in several anatomical sites^{14,15}.

Conclusion

Cases of Pott's tumor are still being reported, especially in adolescent males. It can very frequently be associated with intracranial complications; therefore, special attention should be paid to neurological symptoms. A cranial CT scan will allow us to make a definitive diagnosis and evaluate possible orbital or intracranial complications. Treatment should be started promptly and will be a combination of prolonged antibiotic therapy, endoscopic sinus surgery, and external drainage when required depending on the extent of the infection.

Declaration of competing interest

The authors declare no potential conflicts of interest with respect to the research, authorship, and/or publication of this article. There are no financial conflicts of interest to disclose. We did not receive any financial support.

Consent for publication

Written informed consent has been obtained from the patient for the use of images and any associated data.

Funding sources

This work did not receive any contribution, funding or scholarship.

Bibliographic references

1. Kombogiorgas D, Solanki GA. The pott puffy tumor revisited: neurosurgical implications of this unforgotten entity: case report and review of the literature. J Neurosurg. 2006 Aug;105(2 Suppl):143-9. DOI: https://doi.org/10.3171/ ped.2006.105.2.143.

2. Flamm ES. Percivall Pott: an 18th century neurosurgeon. J Neurosurg. 1992 Feb;76(2):319-26. DOI: https://doi. org/10.3171/jns.1992.76.2.0319.

3. Bambakidis NC, Cohen AR. Intracranial complications of frontal sinusitis in children: Pott's puffy tumor revisited. Pediatr Neurosurg. 2001 Aug;35(2):82-9. DOI: https://doi. org/10.1159/000050395.

4. Masterson L, Leong P. Pott's puffy tumour: A forgotten complication of frontal sinus disease. Oral Maxillofac Surg. 2009 Jun;13(2):115-7. DOI: https://doi.org/10.1007/s10006-009-0155-7.

5. Tsai BY, Lin KL, Lin TY, Chiu CH, Lee WJ, Hsia SH. et al. Pott's puffy tumor in children. Childs Nerv Syst. 2010 Jan;26(1):53-60. DOI: https://doi.org/10.1007/s00381-009-0954-z. 6. Thomas JN, Nel JR. Acute spreading osteomyelitis of the skull complicating frontal sinusitis. J Laryngol Otol. 1977 Jan;91(1):55-62. DOI: https://doi.org/10.1017/ s0022215100083341.

7. Ketenci I, Unlü Y, Tucer B, Vural A. The pott's puffy tumor: a dangerous sign for intracranial complications. Eur Arch Otorhinolaryngol. 2011 Dec;268(12):1755-63. DOI: https://doi. org/10.1007/s00405-011-1660-5.

8. Bannon PD, McCormack RF. Pott's puffy tumor and epidural abscess arising from pansinusitis. J Emerg Med. 2011 Dec;41(6):616-22. DOI: https://doi.org/10.1016/j. jemermed.2008.04.050.

9. Durur-Subasi I, Kantarci M, Karakaya A, Orbak Z, Ogul H, Alp H. Pott's puffy tumor: multidetector computed tomographyfindings.JCraniofacSurg.2008Nov;19(6):1697-9. DOI: https://doi.org/10.1097/SCS.0b013e31818eed33.

10. Younis RT, Anand VK, Davidson B. The role of computed tomography and magnetic resonance imaging in patients with sinusitis with complications. Laryngoscope. 2002 Feb;112(2):224-9. DOI: https://doi.org/10.1097/00005537-200202000-00005.

11. el-Silimy O. Combined endonasal and percutaneous endoscopic approach to Pott's puffy tumour. Rhinology. 1996 Jun;34(2):119-22.

12. Amstrup J, Penning LW, Hansen JK, Brix N, Andersen G. A 9-year-old boy with a nonmalignant forehead tumor - a rare case of pediatric Pott's puffy tumor. BMC Pediatr. 2023 Jun 17;23(1):300. doi: 10.1186/s12887-023-04117-8.

13. Jung J, Lee HC, Park IH, Lee HM. Endoscopic endonasal treatment of a Pott's puffy tumor. Clin Exp Otorhinolaryngol. 2012 Jun;5(2):112-5. doi: 10.3342/ ceo.2012.5.2.112.

14. Maheshwar AA, Harris DA, Al-Mokhthar N, Evans RA. Pott's puffy tumour: an unusual presentation and management. J Laryngol Otol. 2001 Jun;115(6):497-9. DOI: https://doi.org/10.1258/0022215011908036.

15. Brook I. Microbiology and antimicrobial treatment of orbital and intracranial complications of sinusitis in children and their management. Int J Pediatr Otorhinolaryngol. 2009 Sep;73(9):1183-6. DOI: https://doi. org/10.1016/j.ijporl.2009.01.020.